

117/101/9, R. N. Tagore Road, Baharampur - 742 101, Murshidabad, WB
 T : 03482 259715, M : 94348 59002 / 94741 06772
 E : sreekrishnakripahealthcarehosp@gmail.com

Stalwart Doctors, International protocols, Cutting edge technologies & chemicals,
 Internal & external quality assurance systems ensure excellence in diagnosis

Ganeshha Namah | Sri Sree Ram | Sri Sree Krishna | Namah Shriyaya | Sri Devi Shakri

Sree Krishna Kripa (স্ৰী কৃষ্ণা-ক্ৰিপা)
 Health Care স্ৰী কৃষ্ণা-ক্ৰিপা স্বাস্থ্য সেবা



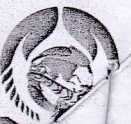

DEPARTMENT OF PATHOLOGY

Sample Id. No. : 18B02/014 Dept. : PAT-0
 Patient : Mrs. Jesmin Bibi
 Age : 38yrs , Sex : F
 Bill Date Time : 02/02/18 08:41
 Collection Date Time : 02/02/18 08:47
 Report Date Time : 02/02/18 10:41

CLINICAL BIOCHEMISTRY

Test-Parameter	Result	Unit	Biological Reference Interval
Serum Urea	99	mg/dL	(15 - 39)
Serum Creatinine	9.7	mg/dl	(0.6 - 1)

EQUIPMENT USED : SIEMENS Dimension Xpand Plus clinical chemistry Internationally Standardized Full Auto system.
 --- End of Report ---

Dr. Indranil Saha
 Chief Pathologist
 MBBS (Cal), MD (Pathology), FGI (Chondigarth)
 Consultant Histologist, Cytologist, Haematologist,
 Immunopathologist & Cancer (ONCO) Pathologist

(Handwritten Signature)

Advanced Pathology Services
 Dimension Xpand Plus Chemistry System, Siemens for Routine & Special Chemistry Estimations
 - ADVIA Centaur CP Immunoassay System, Siemens for CLIA based Hormone Assay & Drug Assay
 - ADVIA Immunoassay System, Siemens for Cancer Markers & Infectious Disease Detection
 - ADVIA Haematology System, Siemens for CBC & 5 parts Differentiation of WBC with Histograms
 - D10 HPLC Solution, Biorad for Thalassemia Detection, Carrier Screening & HbA1c Estimation
 - Microphotographic Image Display for Bone Marrow Studies, FNAC, Biopsy, Fluid Cytology etc

Integrated Diagnostic Services
 - Spiral CT Scan, Siemens, Latest Version
 - Philips & Siemens (Doppler USG & ECHD)
 - US Guided & CT Guided FNAC and Endoscopy
 - Digital X-Ray (600 mA), Siemens
 - Digital EEG, EMG & NCV, PFT, BAER and ECG

Dr. Sukanta Ghosal
 Chief Radiologist
 MBBS (Cal), MD (Radio-diagnosis)
 Army Hospital (R & R), Delhi University

This investigation report supports only as referral guidance to the physicians. The final diagnosis should be made with the co-relation of other clinical findings. For any kind of technical queries relevant to this report, either contact us immediately or further clinical investigations are suggested.