

Dr. Shilanjana Roy

MBBS (Cal), Hons., Gold Medalist
MD (Medicine), DM (Cardiology)
ICVS, R.G.Kar Medical College & Hospital
Consultant Cardiologist
Certified in Diabetes Management (CCEBDM)
Reg. No. : 63730 (WBMC)



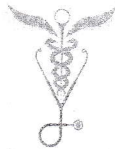

Member :
American College of Cardiology (ACC)
Association of Physicians of India (API)
T : +91 92315 81078
E : shilanjana.roy@gmail.com

Mr. Jyoti Prakash Saha. 76/m. 20/11/18.

Patient's name

Age/Sex

Date

Full of HTN / IHD c mild USD / COPD.
Adv

- Smoker
- Non-diabetic.
- Influvac taken on July, 2018.

- Creat - 1.25
- Hb - 11.8 gm% } 22/8/18
- Hb A1c - 6.2

Sciatica like pain - 2-3 wks.

No l/w fall, trauma

P/R - 78/min R

BP - 170/80 mm Hg

Chest - ↓ VRS B/L

few Rhonchi

CVS - S1+S2 M0.

① Stop Smoking; Low Salt diet
Avoid forward bending, lifting weight.

② Tab. Carvedilol AM (10/5)
- OD (8pm) x cont

③ Tab Amlodae (5mg) - OD (8AM) x cont

④ Tab Concor (2.5) - OD (8AM) x cont

⑤ Seroflo MDI (250) - 2 puffs (10AM - 10AM) BD (c spacer) x cont
(mouth Rinsing)

⑥ Tioga MDI (18 mg) - 1/2 puff OD HS x cont
(c spacer).

⑦ Cap Progab-M OD (75mg) (10pm) -> OD HS x cont.

⑧ Tab myospaz - BD PCX 10 days

X-Ray LS spine AP (Digital) let

Nerve opinion

Chambers

Sab Healthcare, Kalindi +91 33 2522 4591
VIP Apex, Baguiati +91 33 4022 3200

Hatari Medical, Paikpara +91 98303 47302
Apollo Clinic, Sinthi +91 33 2556 3333

Admission

North Hospital, Jhoda, +91 33 6607 0999
Charnok Hospital, Chinar Park, +91 33 4650 0500